

Incidental finding in a newborn with respiratory distress

Achado incidental em um recém-nascido com dificuldade respiratória

Natália Noronha¹, Pedro Pires Epifânio¹, Patrícia Vaz Silva¹, António Pires¹, António Marinho¹, Eduardo Castela¹

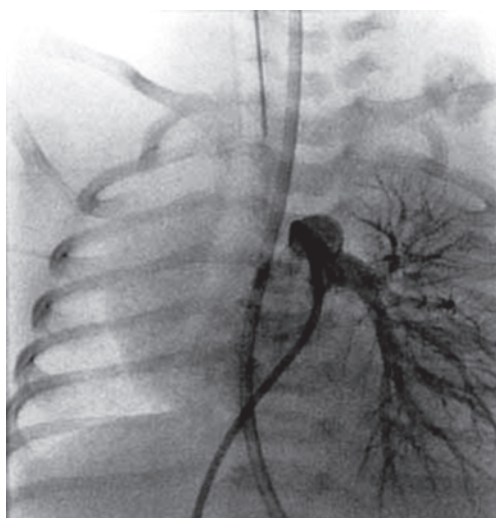

Figure 1. Pulmonary angiography showing absent right pulmonary artery and patent left pulmonary artery branches

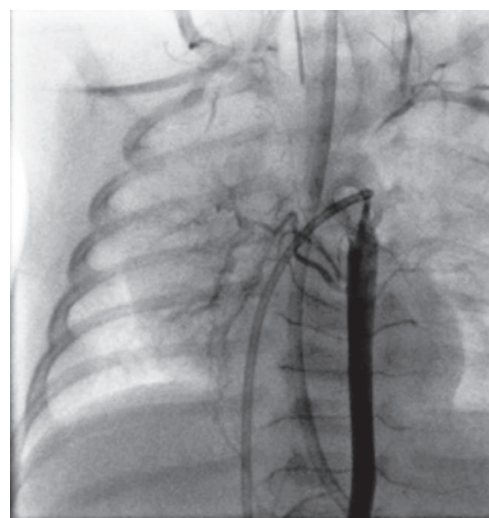

Figure 2. Aortic angiography showing exuberant collateral circulation of the right lung

A full-term 1-day-old male newborn was admitted to the neonatal intensive care unit due to respiratory distress and cyanosis. The sepsis screen was negative and he was diagnosed as transient tachypnea of the newborn. He required supplemental oxygen for the following days and the sepsis screen was repeated and was negative. He remained in respiratory distress, particularly during feeding, and was referred to a pediatric cardiologist.

On transthoracic echocardiography, the heart appeared to be structurally and functionally normal. However the right pulmonary artery was not clearly evident. A computerized tomography angiography was

performed to clarify this finding, but once again it was inconclusive. Nevertheless, hemitruncus and patent ductus arteriosus were ruled out. Subsequently he was catheterized and the pulmonary angiography showed agenesis of the right pulmonary artery (Figure 1), ruling out occult pulmonary branch. The right lung was perfused by the bronchial arterial network (Figure 2) and no other anomalies were found.

He was gradually weaned off oxygen and was discharged home after 7 days. He is currently asymptomatic.

Unilateral absence of the pulmonary artery is a rare congenital lesion with an estimated prevalence of 1/200,000.⁽¹⁾ It is generally associated with other

¹ Hospital Pediátrico, Centro Hospitalar e Universitário de Coimbra, Coimbra, Portugal.

Corresponding author: Natália Noronha – Rua Dr. Afonso Romão, 3030 – Zip code: 3000-602 – Coimbra, Portugal – Phone: +351 239480364 – E-mail: natalianoronhaf@gmail.com

Received on: Jan 23, 2017 – Accepted on: Apr 5, 2017

DOI: 10.1590/S1679-45082017A14001

cardiovascular anomalies, although isolated form may also occur.⁽²⁾ The latter is rarely diagnosed during the neonatal period. The signs may be subtle and easily missed and a high index of suspicion is required to diagnose this entity. In the absence of cardiopulmonary dysfunction, no treatment is required. However, regular follow-up is advised.⁽³⁾

REFERENCES

1. Cakmak G, Gocgun N, Evren E, Saglam ZA. Unilateral Agenesis of Pulmonary Artery. *J Med Cases*. 2013;4(10):667-9.
2. Emren SV, Tülüce SY, Tülüce K. Isolated congenital unilateral agenesis of the left pulmonary artery with left lung hypoplasia in an asymptomatic adult patient. *Acta Cardiol Sin*. 2015;31(6):572-5.
3. Singhi AK, Francis E, Kumar RK. Isolated absence of right pulmonary artery. *Ann Pediatr Cardiol*. 2010;3(2):119-22.